

HELAGO-CZ, s.r.o. Commercial Register maintained by the Regional Court in Hradec Králové Section C, File 17879 Kladská 1082 500 03 Hradec Králové 3 Company ID: 25 96 39 61, VAT: CZ 25963961

Phone: 495 220 229, 495 220 394

Fax: 495 220 154 GSM gate: 602 123 096 E-mail: info@helago-cz.cz Web: http://www.helago-cz.cz **MP2005 - Left Cerebral infarct** Order code: 4003.MP2005



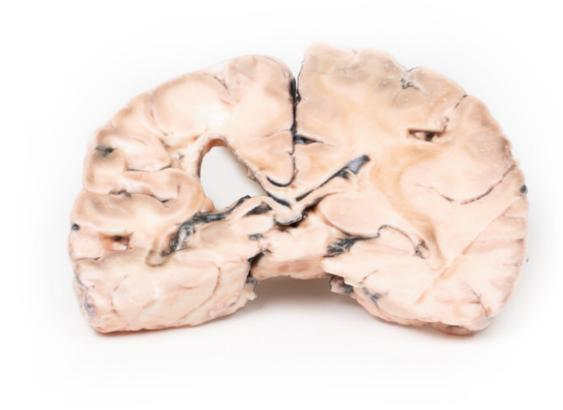

Cena bez DPH

Price with VAT

265,00 Eur

320,65 Eur

Quantitative unit ks

## **Clinical History**

The patient was a 51-year old woman who had a cerebro-vascular accident resulting in a left hemiplegia 2 years prior to death. At necropsy, she had severe generalized atherosclerosis and an old left ventricular myocardial infarct with an overlying mural thrombus.

## **Pathology**

A coronal section of the cerebral hemispheres shows irregular cystic cavities in the territory of distribution of the right middle cerebral artery. The cavities of the infarct have irregular, yellow walls and show partial collapse. There is compensatory dilatation of the left lateral ventricle. On the posterior aspect, the arteries below the mammillary bodies were moderately atheromatous, although this is difficult to visualise macroscopically.

## **Further Information**

Because of the underlying history of myocardial disease with the presence of the mural thrombus, it is assumed that her cerebral infarct was probably caused by a thromboembolus.