

HELAGO-CZ, s.r.o.
Commercial Register maintained by the Regional Court in Hradec Králové
Section C, File 17879
Kladská 1082
500 03 Hradec Králové 3
Company ID: 25 96 39 61, VAT: CZ 25963961
Phone: 495 220 229, 495 220 394

Fax: 495 220 154 GSM gate: 602 123 096 E-mail: info@helago-cz.cz Web: http://www.helago-cz.cz MP1125 - Lung Slab, Hilum removed

Order code: 4003.MP1125



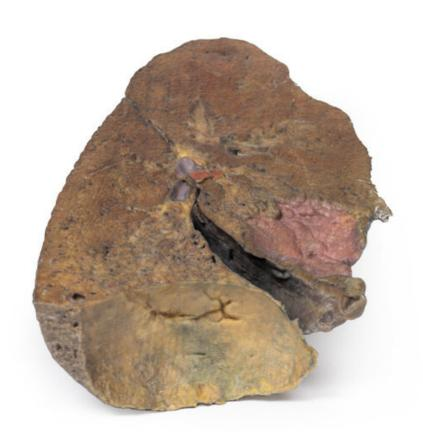

Cena bez DPH 946,00 Eur

Price with VAT 1.144,66 Eur

Parameters

Quantitative unit ks

The lung has been dissected following a parasagittal plane, removing the mediastinal surface. Ordinarily, the pulmonary arteries, veins and bronchi can be observed entering the lung in the hilum – but the primary bronchi cannot be seen in this specimen as they have already divided substantially. It is unclear how far laterally the specimen has been dissected hence the bronchi subdivision level (secondary or tertiary) cannot be determined.

The cardiac impression is formed by the left ventricle of the heart resting on the mediastinal surface of the lung. Although the lung has been

dissected following a parasagittal plane, the cardiac impression can still be observed as it is the most concave area of the medial surface of the lung.

The lung sits above the diaphragm, forming the concave diaphragmatic surface. The pleura has not been preserved in this specimen, but ordinarily, there exists a diaphragmatic recess bounded by the costal and diaphragmatic pleura. This would lie between the lung's diaphragmatic impression and the diaphragm.