HELAGO-CZ, s.r.o.  
Commercial Register maintained by the Regional Court in  
Hradec Králové  
Section C, File 17879  
Kladská 1082  
500 03 Hradec Králové 3  
Company ID: 25 96 39 61, VAT: CZ 25963961  
Phone: 495 220 229, 495 220 394  
Fax: 495 220 154  
GSM gate: 602 123 096  
E-mail: [info@helago-cz.cz](mailto:info@helago-cz.cz)  
Web: <http://www.helago-cz.cz>

## AR402 DIGITAL EAR EXAMINATION TRAINER, WHITE

Order code: **4101.AR402**



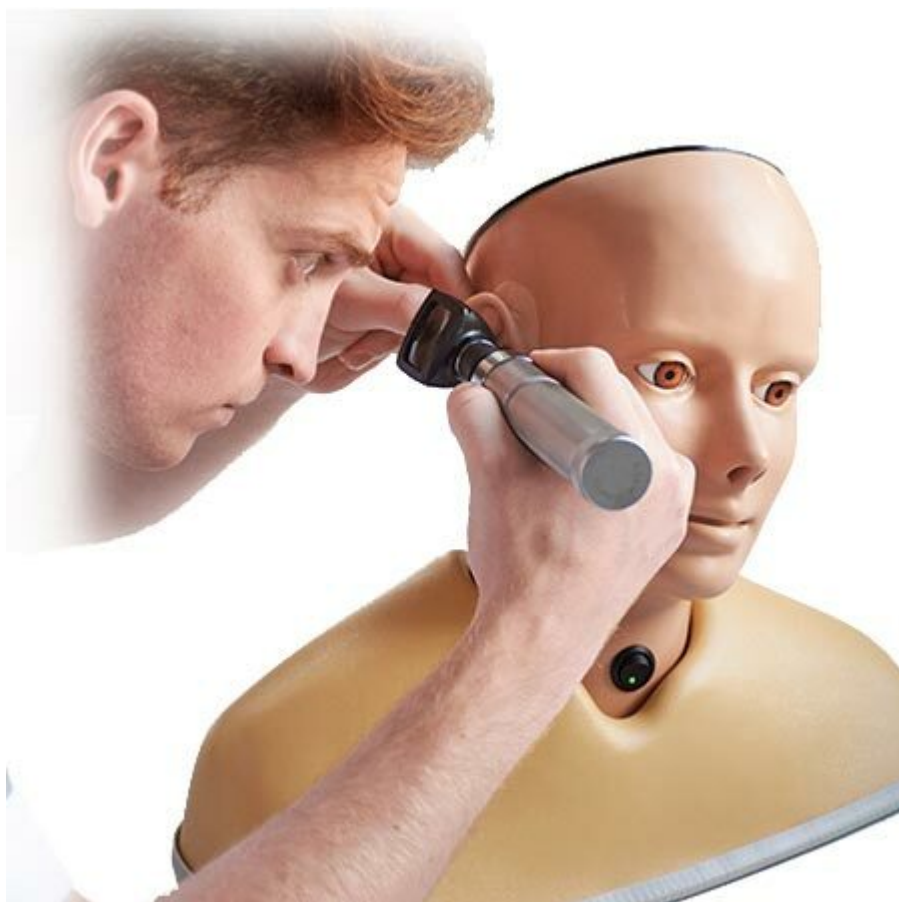

Cena bez DPH	2.448,00 Eur
Price with VAT	2.962,08 Eur

Parameters

Quantitative unit	ks
-------------------	----

Developed in collaboration with Professor Tony Wright, Emeritus Professor of Otolaryngology, our new AR402 DIGITAL EAR EXAMINATION TRAINER has been designed to facilitate the most realistic training experience in ear examination. Using high resolution digital screen technology, the trainer includes 48 common and less common ear conditions as well as an anatomically accurate ear structure to offer a comprehensive training solution for ear examination and use of an otoscope.

## Features

- Simple to set up and use
- Soft, flexible and realistic pinna and ear canal
- High resolution digital display
- Easy to use, digital control for ear conditions

- Examination cover to hide displays of condition numbers
- Battery or worldwide mains power compatible
- Sleep mode to conserve power

## Digital ear conditions

1. Normal I
2. Normal II
3. Ear Wax (Cerumen)
4. Swimmer's Osteoma
5. Fungal Ear I
6. Fungal Ear II
7. Acute Viral Ear
8. Acute Secretory Otitis Media I
9. Resolving Secretory Otitis Media
10. Acute Secretory Otitis Media II
11. Acute Secretory Otitis Media III
12. Perforation following an Acute Suppurative Otitis Media (ASOM)
13. Childhood Glue Ear
14. Glue Ear in a Child with a Dermoid Cyst in the Eardrum
15. Adult Glue Ear
16. A Standard Ventilation Tube in the Membrane
17. Infected Mini Grommet with Otitis Externa Secondary to a Mucus Discharge
18. Permanent Ventilation Tube in Place
19. Large Perforation of the Tympanic Membrane
20. A Posterior Perforation of the Tympanic Membrane
21. Two Small Traumatic Perforations following a Blow to the Ear
22. Subtotal Perforation of the Tympanic Membrane
23. Perforation with Tympanosclerosis
24. Grommet Scar Healed
25. Tympanosclerosis of Tympanic Membrane
26. Posterior Retraction
27. Retraction onto Long Process of the Incus
28. Retraction with Loss of Long Process of the Incus and Keratin Trail
29. Retraction with loss of Long Process of the Incus
30. Posterior Retraction Pocket onto Jugular Bulb and with Middle Ear Fluid
31. Retraction with Early Keratin Build Up
32. Childhood Attic Retraction
33. Deep Attic Retraction
34. Attic retraction Accumulation Keratin - Underlying Cholesteatoma
35. Extensive Accumulation with Cholesteatoma in Middle Ear
36. Wet Cholesteatoma
37. Clean Dry Reconstructed Mastoid Cavity
38. Old Style Mastoid Cavity with Residual Cholesteatoma
39. Mastoid Cavity with Fistula into Lateral Semicircular Canal
40. Congenital Cholesteatoma
41. Large Congenital Cholesteatoma
42. Ear Canal Cholesteatoma I
43. Ear Canal Cholesteatoma II
44. Keratosis Obturans
45. Glomus Tympanicum Tumours
46. Glomus Jugulare Tumour
47. Foreign bodies
48. Aural Polyp

## Includes

- Rigid Carrying Case
- Mains adaptor with worldwide plug fixings
- Instruction Manual